Research Article

ISSN: 0975-5160

Amelioration Effect of Red Cabbage Extract on Copper-Induced Hepatotoxicity and Neurotoxicity in Experimental Animals

Abeer H. Abdel-Halim¹, Amal A. Fyiad¹, Saeed M. Soliman², Mamdouh M. Ali^{*1}

¹Biochemistry Department, Division of Genetic Engineering and Biotechnology, National Research Centre, Dokki 12622, Giza, Egypt.

² Radiation Biology Department, National Centre for Radiation Research, Cairo, Egypt.

Available Online: 14th June, 2015

ABSTRACT

Copper is an essential transitional metal, which acts as cofactors in enzyme-catalyzed reactions. It can be toxic to biological systems when it exceeds the levels of cellular needs. Red cabbage has a positive impact on human health where it is rich in minerals, vitamins, oligosaccharides, and a number of bioactive substances. The present study aimed to investigate the protective effect of red cabbage extract on copper induced hepato- and neuro-toxicity in experimental animals. Forty-eight male Sprague–Dawley rats divided into 6 groups (n=8 rats). Intoxicated group was injected intraperitoneal (i.p.) with copper sulphate (CuSO₄) (3 mg/kg b.w.) 5 days a week for 2 months. The other groups were orally administered with red cabbage extract (200 mg/Kg b. w.) daily for 2 months alone or with CuSo₄ (as pre, post and simultaneous treatment). The activity of serum aspartate transaminase (AST), alanine transaminase (ALT), alkaline phosphatase (ALP) and copper level were demonstrated. Furthermore, hepato- and neuro-antioxidant status such as reduced glutathione (GSH), superoxide dismutase (SOD) and catalase (CAT), lipid peroxidation (LPO), deoxiribonucleic acid (DNA), protein contents and the activity of brain acetylcholinestrase (AChE) were also estimated. The results revealed that copper administration resulted in significant injury in the liver tissue as manifested by increase in serum ALT, AST and ALP activities with increase in copper level and significant injury in the brain tissues as indicated by decrease in AChE activity associated with histopathological changes in both tissues. Moreover, administration of copper resulted in increased the level of LPO, depletion of GSH, as well as decrease in antioxidant enzyme activity of SOD, CAT in both liver and brain. The administration of red cabbage alone did not produce the previous biochemical or histological alteration. Administration of red cabbage to the animals given copper counteracted the development of full-blown liver and brain toxicities. Treatment with the extract reduced substantially both liver and brain injuries and restored the histological and biochemical parameters of hepatotoxicity and neurotoxicity towards normal. The ameliorative effect of pre-treated group is more pronounced than that of both post and simultaneous treated groups. These results suggest that red cabbage extract has ameliorative effect on copper induced hepato- and neuro-toxicity in rats via suppression of oxidative stress, and this extract may have a chelating effect on copper.

Keywords: Red cabbage, Copper, Hepatotoxicity, Neurotoxicity, Oxidative stress, Antioxidants.

INTRODUCTION

Presence of heavy metals, like nickel, cobalt, cadmium, copper, lead, chromium and mercury in air, soil and water can cause bioaccumulation affecting the entire ecosystem and pose harmful health consequences in all life forms^{1,2}. Heavy metals have been used in a wide variety of human activities that have significantly increased both professional and environmental exposure. Unfortunately, disasters have highlighted the toxic effects of metals on different organs and systems³. Copper is an important biological trace element which is necessary for different metabolic functions and enzyme activities such as cytochrome C oxidase, lysyl oxidase, dopamine β-hydroxylase, superoxide dismutase, tyrosinase, ascorbic acid oxidase, and ceruloplasmin, and is essential for the

utilization of iron^{4,5}. Copper at low concentrations is an essential element for organisms but becomes toxic at high concentrations both for plants and animals where, it can induce free radical production such as superoxide, hydrogen peroxide and the hydroxyl radicals resulting in cellular damages as DNA damage, lipid peroxidation, protein modification and other effects, all symptomatic for numerous diseases, involving cancer, cardiovascular disease, diabetes, atherosclerosis, neurological disorders. In particular, adequate copper nutrition is critical during pregnancy and lactation for normal infant development⁶. Thus, tight regulation of copper homeostasis, maintained by mechanisms involving uptake, transport, storage, and excretion is required⁷.

Copper regulation is controlled mainly by the liver, where

Group	AST	ALT	ALP	Copper
	(U/L)	(U/L)	(U/L)	(µg/ dL)
Control	40.13±0.67	38.50±0.42	44.88±1.52	75.33±2.94
Red cabbage treated	41.88±0.67	38.25±0.59	46.25±1.26	89.25±2.82
CuSO ₄ intoxicated	98.38±1.51ª	78.13±1.41 ^a	143.13±5.02 ^a	250.25±15.36 ^a
Red cabbage pre-treated	55.88±1.32 ^{a,b}	42.38±0.73 ^{a,b}	56.38±1.42 ^{a,b}	121.23±4.55 ^{a,b}
Red cabbage post-treated	73.75±1.22 ^{a,b}	$52.38 \pm 0.82^{a,b}$	$75.40{\pm}1.58^{a.b}$	193.91±5.10 ^{a,b}
Simultaneously treated	73.13±1.90 ^{a,b}	$52.50 \pm 0.82^{a,b}$	$71.75 \pm 1.25^{a.b}$	163.15±4.71 ^{a,b}

Table 1: The effect of red cabbage extract on serum liver function and copper content in all tested groups.

Values are expressed as mean \pm SE (n=8), a: Significantly different from normal control group at p < 0.05. b: Significantly different from copper-intoxicated group at p < 0.05.

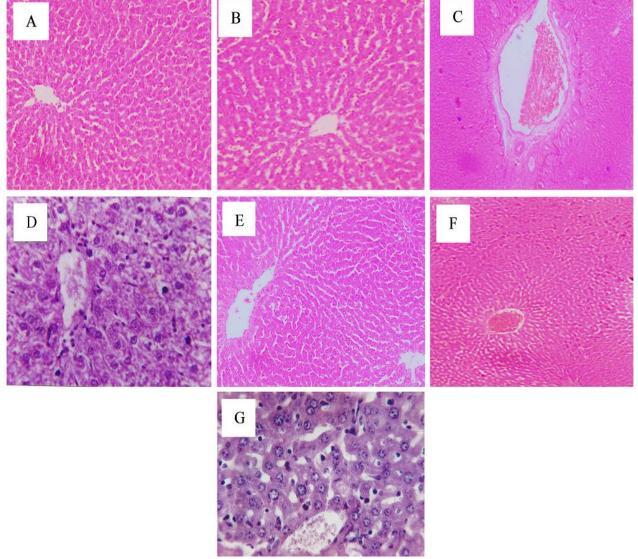

Figure 1: (A): Photomicrograph of control liver rats showing normal cellular architecture, (B): Photomicrograph of rats treated with the extract alone showing normal hepatic lobules with spherical nuclei, well defined cell membrane, normal central vein and mitotic activity, (C, D): Sections of liver rat intoxicated with copper alone showing damage of the hepatic cells. The central vein appears congested with blood cells, the sinusoidal lumens surrounding by Kupffer cells, inflammatory cells appears fibrosis around portal tract and hemorrhage in hepatic artery, (E): Section of rat liver pre-treated with the extract showing normal architectural hepatic cords, dilated blood vessels with minimal infiltration, (F): Section of rat liver simultaneously treated with the extract showing cellular infiltration and congested portal vein, (G): Section of rat liver post-treated with the extract showing congested and dilated blood vessels, pyknosis in the hepatocytes nuclei, vacuolated hepatocytes (H&E, 400x).

it can be mobilized into the circulation or excreted via the bile⁸. In chronic copper poisoning, copper is gradually deposited in the liver without producing any significant

sign. When the hepatic copper storage capacity is exceeded, it may result in hepatocellular necrosis and consequently the liberation of copper from the liver into the blood stream produces hemolysis, jaundice, and renal insufficiency9. Despite the highest concentration of copper being in liver, it is also found in the nervous system reaching concentrations around 70 µM in the cerebrospinal fluid and 200 µM in the synaptic cleft¹⁰. Wilson's disease is characterized by copper toxicity that typically affects the hepatic and nervous systems severely. This autosomal recessive disorder is caused by mutations in the ATP7B gene found on chromosome 13¹¹. Chelating agents and zinc are effective treatments for copper toxicity, via formation of complexes, particularly with glutathione and other small molecules to be excreted, but are inefficient in most patients with fulminant hepatic failure¹².

Nature always stands as a golden mark to exemplify the outstanding phenomenon of symbiosis. Several developing countries as well as developed countries are using natural herbal medicines. Due to economic conditions and availability, plants are the main source of phyto-constituents which treat infectious diseases in some developing countries¹³. Red cabbage (*Brassica oleracea* L.; family Brassicaseae) is a commonly used dietary supplement that is rich in anthocyanins (ATHs) such as cyanidin-3- diglucoside-5-glucoside derivatives with various acetylated groups connected to the diglucoside,

mostly sinapoyl esters¹⁴. In addition, the presence of natural antioxidants such as ascorbic acid, α -tocopherol, β carotene, lutein etc. has been reported in the red cabbage extract^{15,16}. Anthocyanins are glycosylated polyhydroxy and polymethoxy derivatives of 2-phenylbenzopyrylium (flavylium) salts accounting for the colors in several fruits, vegetables and flowers¹⁷. They are water soluble, which facilitates their incorporation into aqueous food systems. ATHs have been reported to be beneficial to health as potent antioxidants and to improve visual acuity¹⁸. Their activities ranged from inhibition of DNA damage in cancer cells *in vitro*¹⁹, induction of insulin production in isolated pancreatic cells²⁰, reduction in inflammatory responses²¹ to protection against age-related decline in brain function²². The red cabbage is excellent sources of fibers. Insoluble fiber helps to prevent constipation and reduce colorectal cancer risk. Soluble fiber helps to reduce blood cholesterol and blood sugar, thereby reducing the risk of heart disease and diabetes 23,24.

The present study aimed to investigate the antioxidant effect of red cabbage extract on hepatotoxicity and neurotoxicity induced by copper in experimental animals with investigation the probable role of this extract as chelating agent to get ride the excess copper from the body.

MATERIALS AND METHODS

Chemicals

CuSO₄ was purchased from ICN pharmaceutical company (USA). All other chemicals and solvents used in this study were of the highest purity and analytical grade, and

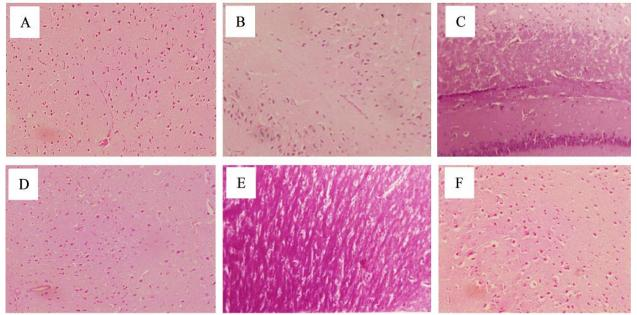

Figure 2: (A): Control rat brain showing normal histological architecture and normal nerve cells, (B): Section of brain treated with the extract alone showing no significant histological alteration in the architectural structure compared with normal control, (C): Section of brain rat treated with toxic alone showing ruptured nerve cell membranes, vacuolated cytoplasm, necrotic and pyknotic nuclei and dilated blood capillary, (D): Section of brain pre-treated with the extract showed preserving near normal architecture of the brain tissue, (E): Section of brain rat simultaneously treated with the extract showing regenerated nerve cell and blood capillary, (F) Section of rat brain post treated with the extract showing the neuroprotective activity as a significant recovery of neuronal damage, and decreased necrosis comparing to copper treated group (H&E, 200x).

Group	GSH	SOD	CAT	TBARS	
	(µg/g tissue)	(µg/g tissue)	(µmol/min/g tissue)	(µmol/g tissue)	
Control	126.88±2.70	196.75±8.75	118.75±2.60	54.4±1.80	
Red cabbage treated	127.5±4.51	286.13±10.40	117.13±4.90	64.92±2.59	
CuSO ₄ intoxicated	39.63±2.30 ^a	145.38±6.19 ^a	35.81±2.85 ^a	190.13±1.14 ^a	
Red cabbage pre-treated	$98.63 \pm 2.42^{a,b}$	261.38±12.20 ^{a,b}	94.29±1.66ª	72.25±1.16 ^{a,b}	
Red cabbage post-treated	72.04±2.13 ^{a,b}	$184.5 \pm 2.49^{a,b}$	$64.49 \pm 1.67^{a,b}$	115.38±4.35 ^{a,b}	
Simultaneously treated	81.93±2.13 ^{a,b}	$180.5 {\pm} 1.57^{a,b}$	$57.95 \pm 2.23^{a,b}$	$105.63 \pm 4.18^{a,b}$	

Table 2: The effect of red cabbage extract on antioxidant status and lipid peroxidation in liver tissues.

Values are expressed as mean \pm SE (n=8), a: Significantly different from normal control group at p < 0.05. b: Significantly different from copper-intoxicated group at p < 0.05.

purchased from Sigma-Aldrich chemic (Deisenhofer,

Germany).

Preparation of red cabbage extract

Red cabbage was obtained from local market, the outer leaves were removed and the inner ones were cut into small pieces and dried in an oven at 50 °C. For each 100 g of dried leaves, 200 ml of acidified ethanol (50% v/v ethanol, 1% acetic acid) was added, with constant stirring by a magnetic stirrer for 16 hrs. The mixture was filtered followed by removal of the solvent on the rotator evaporator and concentrated using freeze dryer (floor model LY-5-FM Snijders, Holland) to give a dark-brown extract²⁵.

Determination of total anthocyanins in red cabbage extract

The total content of anthocyanins in the red cabbage was measured spectrophotometrically using molar extinction coefficient of cyaniding-3,5-diglucoside (26900 L/cm mol) according to Chandrasekhar et al.,25. Anthocyanin content was calculated to be 177 mg/100g extract.

Animals

Forty-eight male Sprague Dawley rats weighing 80-100 gm, obtained from animal house of National Research Centre, Giza, Egypt. Rats were housed in stainless steel cages at a constant temperature 25±2 °C with alternating 12 hours light and dark cycles and allowed water and food (laboratory chow) ad libitum. The rats were acclimatized to laboratory condition for 10 days before commencement of the experiment. Animal procedures were performed in accordance with Guidelines for Ethical Conduct in the Care and Use of Animals at the National Research Centre, Egypt.

Treatment schedule

Rats were divided into 6 groups with 8 rats in each group. Group1: served as control group, rats fed a plain chow diet for 2 months. Group2: served as red cabbage treated group, rats were orally received the extract by gavage (200 mg/Kg b.w., daily) for 2 months. Group3: served as toxic group, rats were injected intraperitoneal (i.p.) with CuSO₄ (3 mg/Kg b.w.) 5 days a week for 2 months. Group 4: served as pre-treated group, rats were orally received red cabbage extract (200 mg/Kg b.w. daily) start one week before (i.p.) injection with CuSO₄. (3 mg/Kg b.w.) for 2 months. Group 5: served as post treated group, rats were injected with CuSO₄ (3 mg/Kg b.w.) start one week before oral treatment with the extract (200 mg/Kg b.w., for 2 month.). Group 6: served as simultaneously treated group, rats received both CuSO₄ (3 mg/Kg b.w.) and the extract (200 mg/Kg b.w.) at the same time for 2 months.

At the end of the treatment protocol, food was withheld for 16-18 hr., animals were anesthetized with ether and blood samples were drawn from the retro-orbital plexus of the individuals of all groups. Samples were left to clot then centrifuged at 3000 rpm for 15 minutes to separate the sera. The serum was used for the assay of aspartate and alaninaminotransferase (AST and ALT), alkaline phosphatase (ALP) activities spectrophotometrically according to the manufacturer's instructions, using reagent kits obtained from Biomerieux (France). The concentration of copper was assayed in serum according to the manufacturer's instructions, using reagent kit obtained from Randox, CU 2340 (Randox laboratories Ltd., Ardmore, Antrim, UK, BT29, 4QY).

After blood collection, all animals were sacrificed by decapitation and the liver and brain of each animal was rapidly excised, weighed, washed with saline and portion of each liver and brain was preserved in 10% formalin in saline and subjected to histopathological examination. The remaining part of each liver and brain divided into 2 parts. The first part was immediately homogenized in ice-cold 10% sucrose buffer. The homogenate was centrifuged at 1700 rpm at 4 °C and the resulting supernatant was stored at -70 °C for biochemical analysis. The second part was immediately homogenized in ice-cold 0.9 % saline for DNA assay.

Histopathological investigation

Immediately after sacrifice, Small pieces of liver and brain tissues were fixed in 10% formalin solution, dehydrated with 90% ethanol, embedded in paraffin, cut into thin sliced section (5 µm thickness), and stained with haematoxylin-eosin dye and then observed under microscope²⁶.

Biochemical analysis

Liver and brain tissue homogenates were used for the estimation of the content of reduced glutathione GSH according to the method of Beutler et al.27, superoxide dismutase (SOD) and catalase (CAT) activities were determined according to Marklund and Marklund²⁸, and Sinha²⁹ respectively. The extent of lipid peroxidation was assayed by the measurement of thiobarbituric acid reactive substances (TBARS) according to Conrad et al.³⁰. DNA was extracted from liver and brain tissues and assayed

Group	GSH	SOD	CAT	TBARS
	(µg/g tissue)	(µg/g tissue)	(µmol/min/g tissue)	(µmol/g tissue)
Control	180.63 ± 7.40	202±2.90	78.16±1.04	50.38±0.08
Red cabbage treated	192.38±2.44	193.25 ± 5.75	75.7±0.60	49.48±0.92
CuSO ₄ intoxicated	50.68±0.90 a	49.79±0.91 ^a	24.1±0.85 a	117.75±3.06 ^a
Red cabbage pre-treated	$142.88 \pm 6.9^{a,b}$	$143.7 \pm 7.70^{a,b}$	60±1.31 ^{a,b}	$60.46 \pm 1.34^{a,b}$
Red cabbage post-treated	$93.25 \pm 2.28^{a,b}$	$89.1 \pm 2.82^{a,b}$	$39.9 \pm 1.17^{a,b}$	$89.1 \pm 2.65^{a,b}$
Simultaneously treated	$96.75 \pm 3.23^{a,b}$	$86.93 {\pm} 2.68^{a,b}$	38±0.80 ^{a,b}	81.68±2.23 ^{a,b}

Table 3: The effect of red cabbage extract on antioxidant status and lipid peroxidation in brain tissues.

Values are expressed as mean \pm SE (n=8), a: Significantly different from normal control group at p < 0.05. b: Significantly different from copper-intoxicated group at p < 0.05.

Table 4: The effect of red cabbage extract on DNA and protein in liver tissues.

Group	Protein	DNA
	(mg/g tissue)	(µg/g tissue)
Control	9.73±0.19	183.60±18.10
Red cabbage treated	9.29±0.14	157.61 ± 11.74
Cu SO ₄ intoxicated	4.41±0.17 ^a	$58.80{\pm}2.7^{a}$
Red cabbage pre-treated	$8.04{\pm}0.22^{a,b}$	$115.60{\pm}2.9^{a,b}$
Red cabbage post treated	5.64±0.13 ^{a,b}	84.92±3.21 ^{a,b}
Simultaneously treated	5.30±0.15 ^{a,b}	85.10±2.25 ^{a,b}

Values are expressed as mean \pm SE (n=8), a: Significantly different from normal control group at p < 0.05. b: Significantly different from copper-intoxicated group at p < 0.05.

Table 5: The effect of red cabbage extract on DN	A, protein and AChE in brain tissues
--	--------------------------------------

Group	Protein	DNA	AChE
	(mg/g tissue)	(µg/g tissue)	ng/g tissue
Control	6.07±0.11	186.88±13	27.23±2.7
Red cabbage treated	5.91±0.16	167.53±7.44	26.00±1.5
CuSO ₄ treated	1.07±0.12 ^a	58.00 ± 2.84^{a}	19.60±2.13ª
Red cabbage pre- treated	3.98±0.13 ^{a,b}	$113.6 \pm 3.68^{a,b}$	25.00±1.5 ^b
Red cabbage post treated	3.10±0.19 ^{a,b}	84.10±3.13 ^{a,b}	$22.00 \pm 1.9^{a,b}$
Simultaneously treated	$2.43 \pm 0.22^{a,b}$	$89.51 \pm 5.16^{a,b}$	$25.55 \pm 1.6^{a,b}$

Values are expressed as mean \pm SE (n=8), a: Significantly different from normal control group at p < 0.05. b: Significantly different from copper-intoxicated group at p < 0.05.

according to the method described by Zhou *et al.*³¹. The total protein content in liver and brain was assayed

according to Lowry *et al.*³². Acetylcholinesterase (AChE) was determined in brain tissue using reagent kit obtained from WKEA Med Supplies Corp (China) according to the manufacturer's instructions.

Statistical analysis

Data were expressed as mean \pm standard error of mean (SEM). Results of biochemical studies were statistically analyzed using one-way analysis of variance (ANOVA). In case of the significant F-ratio, *Posthoc Bonferroni's* test for multiple comparisons was done. All statistics were done using SPSS (Version 17) for Windows (Chicago, IL, USA). Differences were considered significant at a *P* value less than 0.05.

RESULTS

Biochemical analysis

Liver enzymes represent the activities of AST, ALT and ALP in the serum of control and all experimental groups were shown in Table (1). The results showed that the intoxicated $CuSO_4$ group induced a significant increase in the activities of these enzymes compared to those values

of control group. While there was a significant decrease in the activity of liver enzymes in all treated groups compared to copper intoxicated group. The ameliorative effect of pre-treatment is more effective than that of both post and simultaneous treatment. There was no significant change in the activity of these enzymes in red cabbage treated group compared to control group. Serum copper content (Table 1) was significantly increased in CuSO₄ intoxicated group as compared to control group. While the content of serum copper was significantly decreased in all treated groups as compared to CuSO₄ intoxicated group. The ameliorative effect of pre-treated group is more effective than that of both post and simultaneous treated group. There was no significant change in the level of copper in in red cabbage treated group compared to control group. Hepatic histopathological features of control and experimental groups of rats were illustrated in (Fig. 1A-G). In this study, liver sections of the control rat showed the normal hepatocytes architecture and the central vein. Damage to hepatic structure integrity induced by CuSO₄(3 mg/Kg b.w.) is further supported by our histopathological examination, where the central vein appears congested

with blood cells, the sinusoidal lumens surrounding by

Kupffer cells, inflammatory cells appears, fibrosis around portal tract and hemorrhage in hepatic artery. Treatment with red cabbage extract alone (200 mg/Kg b.w.) showed normal hepatocytes architecture. The pre-treatment with red cabbage extract showed normal architecture and dilated blood vessels with minimal infiltration, the simultaneous treatment showed cellular infiltration and congested portal vein, while the post treatment showed congested and dilated blood vessels, pyknosis in the hepatocytes nuclei and vacuolated hepatocytes.

The histopathological features of control and experimental groups of brain tissues were illustrated in (Fig. 2A-F). Brain of a control rat showed normal histological architecture and normal nerve cells. The intoxicated CuSO₄ group showed ruptured nerve cell membranes. vacuolated cytoplasm, necrotic and pyknotic nuclei and dilated blood capillary. The treatment with red cabbage extract alone showed no significant histological alteration in the architectural structure compared with normal control. The pre-treatment showed normal architecture, the simultaneous treatment showed regenerated nerve cell and blood capillary, while the post treatment confirmed the neuroprotective activity as a significant recovery of neuronal damage, and decreased necrosis was evident against CuSO₄-induced oxidative damage in the brain of the rats, which is similar to their control.

The level of GSH and TBARS as well as the activities of both SOD and CAT were measured as an index of antioxidant status of liver and brain tissues. Table (2) and (3) showed that the injection of CuSO₄ decreased the level of GSH and the activities of SOD and CAT and increased the level of TBARS in liver and brain tissues as compared to control group. While the treatment with red cabbage extract showed a significant increase in level of GSH and the antioxidant enzyme activities with a significant decrease in the level of TBARS in liver and brain tissues as compared to CuSO₄ intoxicated group. The ameliorative effect of pre-treated group is more pronounced than that of both post and simultaneous treated groups. There was no significant change in antioxidant enzyme activities or lipid peroxidation of red cabbage treated group compared to control group.

Hepatic and neuro DNA as well as protein content were significantly decreased in $CuSO_4$ intoxicated group as compared to control group (Table 4 & 5). While the treatment with red cabbage extract resulted in a significant improvement in the contents of DNA and protein. The improvement in pre-treated group is more clearly than that of both post and simultaneous treated groups. There was no significant change in DNA and protein content in red cabbage treated group compared to control.

Table (5) showed that the concentration of AChE in the brain tissues was significantly decreased in CuSO₄ intoxicated group as compared to control group. The treatment with red cabbage ameliorates the level of AChE when compared with CuSO₄ group. There was no significant change in the level of this enzyme in red cabbage treated group when compared to control group.

DISCUSSION

Copper is an integral part of many important enzymes involved in a number of vital biological processes where its over-exposure might produce wide adverse effects in different physiological systems^{5,33}. In the last decade, attention has been drawn to the health promoting activity of phenolic compounds to which anthocyanins also belong³⁴. Red cabbage is a rich source of anthocyanins possessing strong antioxidant activity. The anthocyanins display marked stability, and can be used as natural food colorants as well as dietary antioxidants, where they have an important role in the prevention of diseases associated with oxidative damage. Therefore, the beneficial proprieties of the red cabbage extract should be widely spread to popularize functional food and detoxifying diet reducing the risk of dangerous diseases resulting from heavy metal pollution of the environment. Moreover, it may become potentially attractive, inexpensive and readily available at a large scale, raw material for pharmaceutical, cosmetic and food industries³⁵. Therefore, we tried to investigate the ameliorative effect of red cabbage extract on the hepato- and neuro-toxicity induced by CuSO4 in rats.

In the present study administration of CuSO₄ to rats resulted in a significant elevation in AST, ALT and ALP in the serum when compared to control. Similar observations were reported in many experimental investigations on animals exposed to copper³⁶. Pal et al.³⁷ explained that ALT and AST activities were significantly increased in serum of copper-intoxicated rats, indicating widespread tissue damage. Ali et al.38 explained that elevated levels of serum enzymes (ALT, AST and ALP) activities are inductive of cellular leakage and loss of functional integrity of cell membrane in liver. On the other hand, treatment with red cabbage extract attenuated the activities of these enzymes indicating an improvement in liver function. The ameliorative effect in pre-treated group was more effective than post and simultaneous treated groups, which indicate the protective effect of red cabbage extract. Treatment with red cabbage extract alone did not affect the activities of these enzymes indicating the safe use of red cabbage extract.

Acetylcholine (ACh), the principal neurotransmitter of the cholinergic neurons, is one of the main neurotransmitters involved in neurodegenerative diseases³⁹ and is related to cognitive functions involved in the learning and memory process⁴⁰. The synaptic cholinergic transmission depends on the AChE activity, since this enzyme promotes the hydrolysis of the neurotransmitter ACh in choline and acetic acid, resulting in the terminus of the transmission of the nervous impulse in the synapses⁴¹. AChE is used as a biomarker of the cholinergic function, since its activity is inhibited by different toxic agents, such as pesticides⁴¹ and heavy metals⁴². Our results found that AChE activity was decreased in brain tissue of CuSo₄ intoxicated group compared to control group. While the treatment with red cabbage extract ameliorated its activity indicating its protective effect.

In agreement with our results, Pohanka⁴³ reported that cupric ions were able to inhibit AChE. The AChE inhibition may be due to an action of Cu^{2+} on the catalytic

site of the enzyme by an electrostatic interaction involving specific amino acidic residues in the active site⁴⁴. Another valid explanation could be the metal ions cause conformational changes that result in loss of catalytic activity ⁴⁵. Pal et al.³⁷ explained that copper-administered animals exhibited significantly decreased serum AChE activity and impaired neuromuscular coordination and spatial memory compared to control rats. The in vitro studies on the inhibition of AChE by different metals and petroleum hydrocarbons indicated that lead, cadmium and copper are the most predominant inhibitor on marine snail⁴⁶. Inhibition of AChE in fish exposed to paragut and CuSO₄ (as pesticides) may serve as an indicator of hazard due to application of these chemicals in the natural environment⁴⁷. Halatek *et al.* ⁴⁸ showed that the impairment of learning and memory processes in copperintoxicated animals might be because of the neurotoxic effects of Cu toxicity on AChE activity.

In this study, damage to hepatic structure integrity induced by CuSO₄ is further supported by our histopathological examination, where the central vein appears congested with blood cells, the sinusoidal lumens surrounding by Kupffer cells, inflammatory cells appears, fibrosis around portal tract and hemorrhage in hepatic artery. The histopathological features of brain tissues showed that CuSO₄ administration induced ruptured nerve cell membranes, vacuolated cytoplasm, necrotic and pyknotic nuclei and dilated blood capillary. In addition, there was a marked decrease in the antioxidant defense system as manifested by the significant increase in lipid peroxidation; reduce the level of GSH and a significant decrease in the activity of antioxidant enzyme activity of SOD and CAT. This can be explain by the fact that, although normally, copper bound to proteins, it may be released and become free to catalyze the formation of highly reactive hydroxyl radicals, which can directly damage lipids, proteins, and nucleic acids⁴⁹. Oxidative damage has been linked to chronic copper-overload and/or exposure to excess copper caused by accidents, occupational hazards, and environmental contamination. Additionally, copper-induced oxidative damage has been implicated in disorders associated with abnormal copper metabolism and neurodegenerative changes³³ (Gaetke and Chow, 2003). SOD, CAT and GSH are important scavengers of superoxide ion and hydrogen peroxide. These enzymes prevent generation of hydroxyl radical and protect the cellular constituents from oxidative damage⁵⁰. On the other hand, treatment with red cabbage extract counteracted the development of full-blown liver and brain toxicities, through restored the biochemical parameters as well as oxidative status of hepatotoxicity and neurotoxicity towards normal with minimal histologic abnormalities, The ameliorative effect of pre-treatment was more effective than post and simultaneous treatment. In addition, the level of TBARS was significantly increased in copper intoxicated group, as compared to control group in both tissues. While the treatment with red cabbage extract attenuated the level of TBARS in treated groups when compared to copper group in both tissues. Posmyk et al.⁵¹ mentioned that high Cu⁺² concentration provoked

oxidative stress and enhanced TBARS content in tissues. A lower level of TBARS was correlated with high ATH content, it could be resulted from the fact that PhC, which could be also substrates for different peroxidases, can protect against metal stress. Jagdish et al.¹⁵ recorded that the presence of flavonoids was reported in red cabbage species and flavonoids have good therapeutic potential in inflammation and pain. Red cabbage extract has prevented oxidative stress induced in liver and brain of animals because of the presence of isothiocyanates (glucosinolate), vitamins A, B, C and anthocyanins which were found to have the strongest antioxidant power. Anthocyanins in cabbage extract significantly attenuated alterations in the cardiac and hepatic antioxidants and lipid peroxidation, and histopathological changes in cardiac and hepatic tissue¹⁶.

The results also revealed that the contents of DNA and protein were significantly decreased in copper intoxicated group as compared to control group, while the treatment with red cabbage extract improved the levels of protein and DNA. The ameliorative effect in red cabbage pre-treated group was more pronounced than that in post and simultaneous treated groups. This can be due to that free copper causes toxicity through generating reactive oxygen species such as superoxide, hydrogen peroxide, and the hydroxyl radical resulted in damaging proteins, lipids and DNA⁵². Experimental studies confirmed that copper is also capable of inducing DNA strand breaks and oxidation of bases⁵³. Otherwise, Sarma and Sharma⁵⁴ showed that DNA stabilization resulted from a direct anthocyanins interaction with phosphate backbone. Probably cyanidin and DNA associate to form a complex and such a copigmentation protects both DNA and ATH from the damage caused by OH. Similarly, Mas et al.⁵⁵ confirmed the abilities of different anthocyanins-monoglucosides to stabilize DNA triple-helical complexes. Moreover, anthocyanins being antimutagens are probably able to protect DNA by reacting with electrophilic metabolites or by masking nucleophilic centers of DNA⁵⁶.

Chelating agents are commonly used to enhance urinary copper excretion. Chelators compete with binding sites for metals and produce a water-soluble complex with copper, which is then excreted into urine or bile¹². In the present study copper contents in copper group was significantly increased when compared to control group, while the concentration of copper was significantly decreased in treated groups as compared to copper group. This may be due to the chelation of copper by red cabbage extractcontaining sulphur, our finding was in consistent with Lopes et al.⁵⁷ who explained that red cabbage anthocyanins have a high tendency to chelate heavy metals. In particular, the hydroxyl and carbonyl groups of phenolic compounds can strongly bind copper and iron. This chelating behavior renders phenolic compounds strong candidates in preventing metal-catalyzed free radical formation.

CONCLUSION

According to the results obtained in the present study, red cabbage extract played a protective role against copper toxicity in rat liver and brain via suppression of oxidative stress, and this extract may have a chelating effect on copper where it contains sulphur which may form a complex with copper to be less toxic and can be excreted via urine or bile. However, further studies are needed to fully elucidate the mechanism of this protection.

REFERENCES

- Sethy SK, Ghosh S (2013). Effect of heavy metals on germination of seeds. J Nat Sci Biol Med 4(2): 272– 275.
- 2. Waseem A, Arshad J, Iqbal F, Sajjad A, Mehmood Z, Murtaza G (2014). Pollution status of Pakistan: A retrospective review on heavy metal contamination of water, soil, and vegetables. BioMed Research International 2014: 1-29.
- Vassallo DV, Simões MR, Furieri LB, Fioresi M, Fiorim J, Almeida EA, Angeli JK, Wiggers GA, Peçanha FM, Salaices M (2011). Toxic effects of mercury, lead and gadolinium on vascular reactivity. Braz J Med Biol Res 44(9): 939-946.
- Goyer RA (1991). Toxic effects of metals. In: Amdur MO, Doull J, Klaasen CD (eds.). Casarett and Doull's Toxicology. 4th ed., New York: Pergamon Press, pp. 653-655.
- 5. Babaei H, Kheirandish R, Ebrahimi L (2012). The effects of copper toxicity on histopathological and morphometrical changes of the rat testes. Asian Pacific Journal of Tropical Biomedicine 2(3), S1615-S1619.
- Espín S, Martínez-López E, Jiménez P, María-Mojica P, García-Fernández AJ (2014). Effects of heavy metals on biomarkers for oxidative stress in *Griffon vulture* (Gyps fulvus). Environ Res 129: 59-68.
- Lalioti V, Muruais G, Tsuchiya Y, Pulido D, Sandoval IV (2009). Molecular mechanisms of copper homeostasis. Front Biosci 14: 4878–4903.
- Linder MC, Hazegh-Azam M (1996). Copper biochemistry and molecular biology. Am J Clin Nutr 63: 797S-811S.
- Underwood EJ, Suttle NF (1999). The mineral nutrition of livestock. 3rd ed. Wallingford, U.K.: CABI Publishing;.
- Mathie A, Sutton GL, Clark CE, Veale EL (2006). Zinc and copper: pharmacological probes and endogenous modulators of neuronal excitability. Pharmacol Ther 111: 567-583.
- 11. Gateau C, Delangle P (2014). Design of intrahepatocyte copper (I) chelators as drug candidates for Wilson's disease. Ann N Y Acad Sci 1315: 30-36.
- 12. Sears ME (2013). Chelation: Harnessing and enhancing heavy metal detoxification - A review. Scientific World Journal 2013: 1-13.
- 13. Sofowora A (1996). Research on medicinal plants and traditional medicine in Africa. Journal of alternative and complementary medicine 2(3): 365-372.
- 14. Scalzo RL, Genna A, Branca F, Chedin M, Chassaigne H (2008). Anthocyanin composition of cauliflower (*Brassica oleracea* L, var. botrytis) and cabbage (*B. oleracea* L. var. capitata) and its stability in relation to thermal treatments. Food Chemistry 107: 136-144.

- 15. Jagdish Singh AK, Upadhyay A, Bahadur B, Singh B, Singh KP, Mathura Rai AK (2006). Antioxidant phytochemicals in cabbage (*Brassica oleracea* L. var. capitata). Sci Hort 108: 233-237.
- 16. Sankhari JM, Thounaojam MC, Jadeja RN, Devkar RV, Ramachandran AV (2012). Anthocyanin-rich red cabbage (*Brassica oleracea* L.) extract attenuates cardiac and hepatic oxidative stress in rats fed an atherogenic diet. J Sci Agric 92: 1688-1693.
- Marianne D, Wesergaard N, Stapelfeldt H (2001). Light and heat sensitivity of red cabbage extract in soft drink model systems. Food Chemistry 72: 431-437.
- 18. Liu X, Xiao G, Chen W, Xu Y, Wu J (2004). Quantification and purification of mulberry anthocyanins with macroporous resins. J Biomed Biotechnol 5: 326-331.
- 19. Hou DX (2003). Potential mechanism of cancer chemoprevention by anthocyanin. Curr Mol Med 3: 149-159.
- 20. Jayaprakasam B, Vareed SK, Olson LK, Nair MG (2005). Insulin secretion by bioactive anthocyanins and anthocyanins present in fruits. J Agric Food Chem 53: 28-31.
- 21. Tall JM, Seeram NP, Zaho CS, Nair MG. Meyer RA, Raja SN (2004). Tart cherry anthocyanins suppress inflammation-induced pain behavior in rat. Behav Brain Res 153:181-192.
- 22. Lau FC, Shukitt-Hale B, Joseph JA (2006). Beneficial effects berry fruit polyphenols on neuronal and behavioralaging. J Sci Food Agric 86: 2251-2255.
- 23. Aml FM, Ibrahim HS, Shalaby MA (2010). Protective effect of broccoli and red cabbage against hepatocellular carcinoma induced by N-Nitrosodiethylamine in rats. Journal of American Science 6(12): 1136-1144.
- 24. Neelufar S, Alekhya T, Sudhakar K (2012). Pharnacognostical and phytochemical evaluation of *Brassica Oleracealinn* var *Capitataf Rubra* (The red cabbage). J of pharmaceutical biology 2(2): 43-46.
- 25. Chandrasekhar J, Madhusudhan MC, Raghavarao KSMS (2012). Extraction of anthocyanins from red cabbage and purification using adsorption. Food Bioproduct Processing 90: 615-623.
- 26. Ross MH, Reith EJ, Romrell LJ (1989). Histology. A text and atlas. Baltimore. Williams & Wilkins, Maryland.
- 27. Beutler E, Duron O, Kelly B (1963). Improved method for the determination of blood glutathione. J Lab Clin Med 61: 882-888.
- 28. Marklund S, Marklund GA (1974). Simple assay for super oxide dismutase using autooxidation of pyrogallol. Eur J Biochem 47: 469-472.
- 29. Sinha AK (1972). Colorimetric assay of catalase. Analytical Biochem 47(2): 389-394.
- 30. Conrad CC, Grabowski DT, Walter CA, Sabla S, Richardson A (2000). Using MT ^{-/-} mice to study metallothionein and oxidative stress. Free Rad Biol Med 28: 447-462.
- 31. Zhou T, Zhou G, Song W, Eguchi N, Lu W, Lundin E (1999). Cadmium-induced apoptosis and changes in

expression of p53, c-jun, and MT-1 genes in testes and ventral prostate of rats. Toxicology 142: 1-13.

- 32. Lowry OH, Rosebrough NJ, Farr AL, Randall RJ (1951). Protein measurement with the folin phenol reagent. J Biol Chem 193: 265-275.
- 33. Gaetke LM, Chow CK (2003). Copper toxicity, oxidative stress, and antioxidant nutrients. Toxicology 189(1-2): 147-163.
- 34. Kowalczyk E, Krzesiński P, Kura M, Szmigiel B, B£aszczyk J (2003). Anthocyanins in medicine. Pol J Pharmacol 55: 699–702.
- 35. Posmyk MM, Krystyna M. Janas KM, Kontek R (2009). Red cabbage anthocyanin extract alleviates copper-induced cytological disturbances in plant meristematic tissue and human lymphocytes. Biometals 22: 479–490.
- 36. Li YW, Wang XH, Nin Q, Luo XP (2008). Excessive copper induces hepatocyte apoptosis and affects Bax and Bcl-2 expression in rat liver. Zhongguo Dang Dai Er Ke Za Zhi 101: 42–46.
- 37. Pal A, Badyal RK, Vasishta RK, Attri SV, Thapa BR, Prasad R (2013). Biochemical, histological, and memory impairment effects of chronic copper toxicity: A model for non-Wilsonian brain copper toxicosis in Wistar rat. Biol Trace Elem Res 153(1-3): 257-268.
- 38. Ali MM, Abdel-Halim AH, Mahmoud AE, Abd El-Kader MA, Soliman SM (2014).
- 39. Wacker P, Nunes PV, Forlenza OV (2005). Deliriume demência no idoso: existem fatores de risco comuns? Ver Psiq Clín 32(3): 113-118.
- 40. Blockland A (1996). Acetylcholine: A neurotransmitter for learning and memory? Brain Research review 21: 285-300.
- 41. Taylor P (1996). Anticholinesterase agents. In: Hardman JG, Gilman AG, Limbird LE (eds.): Goodman & Gilman's the Pharmacological Basis of Therapeutics. 9th ed. New York: McGraw-Hill Companies, pp. 161-176.
- 42. Frasco MF, Colletier J-P, Weik M, Carvalho F, Guilhermino L, Stojan J, Fournier D (2007). Mechanisms of cholinesterase inhibition by inorganic mercury. FEBS J 274: 1849-1861.
- 43. Pohanka M (2014). Copper, aluminum, iron and calcium inhibit human acetylcholinesterase in vitro. Environ Toxicol Pharmacol 37(1): 455-459.
- 44. Berman HA, Leonard K (1990). Ligand exclusion on acetylcholinesterase. Biochemistry 29: 10640-10649.
- 45. Del-Ramo J, Torreblanca A, Diaz-Mayans J (1993). Toxicity Delos Metals. In: Metals in Biological

Systems, But A and Azcue J (Eds.). Promociones y Publicationes Universitaries, Barcelona, pp. 143-162.

- 46. Gaitonde D, Sarkar A, Kaisary S, Silva CD, Dias C, Rao DP, Ray D, Nagarajan R, De Sousa SN, Sarker S, Patill D (2006). Acetylcholinesterase activities in marine snail (*Cronia contracta*) as a biomarker of neurotoxic contaminants along the Goa coast, West coast of India. Ecotoxicology 15(4): 353-358.
- 47. Nemcsók J, Németh À, Buzás ZS, Boross L (1984). Effects of copper, zinc and paraquat on acetylcholinesterase activity in carp (*Cyprinus carpio* L.). Aquatic Toxicology 5(1): 23–31.
- 48. Halatek T, Lutz P, Krajnow A, Stetkiewicz J, Domeradzka K, Swiercz R, Wasowicz W (2011). Assessment of neurobehavioral and biochemical effects in rats exposed to copper smelter dusts. J Environ Sci Health A Tox Hazard Subst Environ Eng 46(3): 230–241.
- 49. Prohaska JR, Gybina AA (2004). Intracellular copper transport in mammals. J Nutr 134:1003–1006.
- 50. Messaoudi I, El Heni J, Hammouda F, Said K, Kerkeni A (2009). Protective effects of selenium, zinc, or their combination on cadmium induced oxidative stress in rat kidney, Biol Trace Elem Res 130: 152-161.
- 51. Posmyk MM, Kontek R, Janas KM (2009). Antioxidant enzymes activity and phenolic compounds content in red cabbage seedlings exposed to copper stress. Ecotoxicol Environ Saf 72(2): 596-602.
- 52. Brewer GJ (2010). Copper toxicity in the general population. Clin Neurophysiol 121: 459-460.
- 53. Brezova V, Valko M, Breza M, Morris H, Telser J, Dvoranova D, Kaiserova K, Varecka L, Mazur M, Leibfritz, D (2003). Role of radicals and singlet oxygen in photoactivated DNA cleavage by the anticancer drug Camptothecin: An Electron paramagnetic resonance study. J Phys Chem B 107: 2415-2425.
- 54. Sarma AD, Sharma R (1999). Anthocyanin-DNA copigmentation complex: mutual protection against oxidative damage. Phytochemistry 52: 1313–1318.
- 55. Mas T, Susperregui J, Berke B, Cheze C, Moreau S, Nuhrich A, Vercauteren J (2000). DNA triplex stabilization property of natural anthocyanins. Phytochemistry 53: 679–687.
- 56.De Flora S (1998). Mechanisms of inhibitors of mutagenesis and carcinogenesis. Mutat Res 402:151–158.
- 57. Lopes GKB, Schulman HM, Hermes-Lima M (1999) Polyphenol tannic acid inhibits hydroxyl radical formation from Fenton reaction by complexing ferrous ions. Biochem Biophys Acta 1472: 142–152.